кјім≁

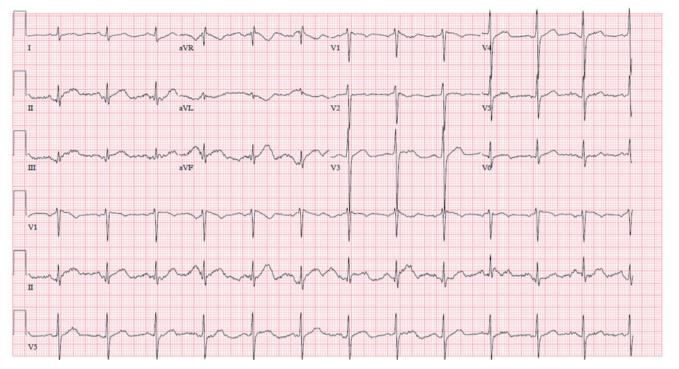

Supplementary Figure 1. The initial electrocardiogram showed ST-segment elevation in leads II, III, suggesting ST-segment elevation acute coronary syndrome.